AIS Pennl (877) 727-6800

PennHIP Report

www.antechimagingservices.com

Owner's Copy

Referring Veterinarian: Dr Jeffrey Brubaker Clinic Name: Stayton Veterinary Hospital Clinic Address: 1308 North First Ave Email: jbrubaker@staytonveterinary.com Stayton, OR 97383 Phone: (503) 769-7387 Fax: (503) 769-9832

Patient Information

Client: Garfias, Sydney	Tattoo Num:
Patient Name: Atari	Patient ID: 37257
Reg. Name: Atari Kobayashi of Moro	Registration Num:
PennHIP Num: 128447	Microchip Num: 985000005844286
Species: Canine	Breed: WHITE SWISS SHEPHERD DOG
Date of Birth: 10 Jun 2018	Age: 9 months
Sex: Male	Weight: 62 lbs/28.1 kgs
Date of Study: 25 Mar 2019	Date Submitted: 25 Mar 2019
Date of Report: 27 Mar 2019	

Findings

Distraction Index (DI): Right DI = 0.37, Left DI = 0.35. Osteoarthritis (OA): No radiographic evidence of OA for either hip. Cavitation/Other Findings: No cavitation present.

Interpretation

Distraction Index (DI): The laxity ranking is based on the hip with the greater laxity (larger DI). In this case the DI used is 0.37.

OA Risk Category: The DI is between 0.31 and 0.49. This patient is at mild risk for hip OA. **Distraction Index Chart:**

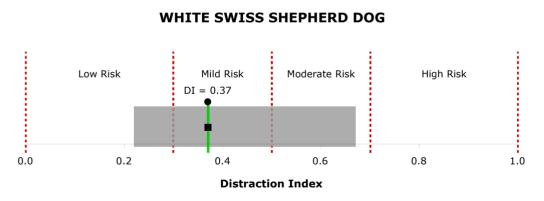

BREED STATISTICS: This interpretation is based on a cross-section of 55 canine patients of the WHITE SWISS SHEPHERD DOG breed in the AIS PennHIP database. The gray strip represents the central 90% range of DIs (0.22 - 0.67) for the breed. The breed average DI is 0.37 (solid square). The patient DI is the solid circle (0.37).

SUMMARY: The degree of laxity (DI = 0.37) falls within the central 90% range of DIs for the breed. This amount of hip laxity places the hip at a mild risk to develop hip OA. No radiographic evidence of OA for either hip.